



Learn **by Doing**



1

MSK MRI

Kuala Lumpur Saturday 11th February

Program

KNEE



HIP

0800-0830



Welcome Coffee & Registration

0830-1000

**MENISCUS
CARTILAGE
DEGENERATION**

Tears, degeneration and developmental variants
Fissuring, Delamination, Loose bodies, Bone changes
Degenerative joint disease and synovitis

1000-1020



Morning Break

1020-1230

**LIGAMENTS

POSTERIOR
CORNER**

Tears and strains ACL, PCL, LCL, MCL
Normal, complicated and torn ACL grafts
Posterolateral and posteromedial corner injuries

Guided Dicom Viewing and Review

1230-1315



Lunch

1315-1500

**OCD
BONE MARROW
PATELLA**

CT / MRI Feature of OCD. Whats important to know
Stress fractures, SONK, Regional Osteoporosis
Cartilage, Maltracking, Dislocation, Patella tendon

1500 -1520



Afternoon Break

HIP

1520- 1645

**LABRUM
FAI
DYSPLASIA**

Normal variants, tears and paralabral cysts
Xray and MRI features of impingement
Xray and MRI features of hip dysplasia

1645 - 1800

Guided Dicom Viewing and Review

1800 - 1930

Welcome Reception Refreshments



Learn by Doing



2

MSK MRI

Kuala Lumpur Sunday 12th February

Program

HIP



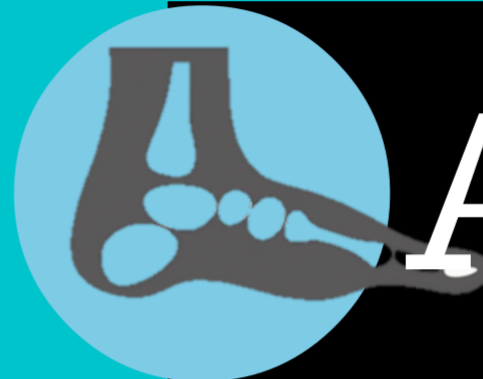

ANKLE

0800-0830



Welcome Coffee

0830-1000

**GLUTEAL
HAMSTRINGS**

Features of gluteal tears, tendinosis and bursitis
Tears and tendinosis

BONE MARROW

AVN, stress fractures and regional osteoporosis

1000-1020



Morning Break

ANKLE AND FOOT

1020-1230

**LIGAMENTS
TENDONS**

Medial, Lateral and Syndesmotic Tears
Tears, tendinosis , tenosynovitis and retinacula.

Guided Dicom Viewing and Review

1230-1315



Lunch

1315-1500

**ACHILLES
PLANTAR FASCIA
MIDFOOT**

Achilles tears, tendinosis and bursitis
Plantar Fasciitis and tears
CT, MRI and Xray feature of Coalition

1500 -1520



Afternoon Break

1520 -1645

**MIDFOOT
TOES**

Lis Fanc Fractures and Ligaments
Mortons Neuroma, Intermetatarsal Bursa and
Plantar Plates

1645 - 1745

Guided Dicom Viewing and Review